

## Common Benign Skin Lesions

Every day during clinic I get asked to check various lesions on patient's skin. This is a list of the most common benign skin lesions my colleagues and I see in the office.



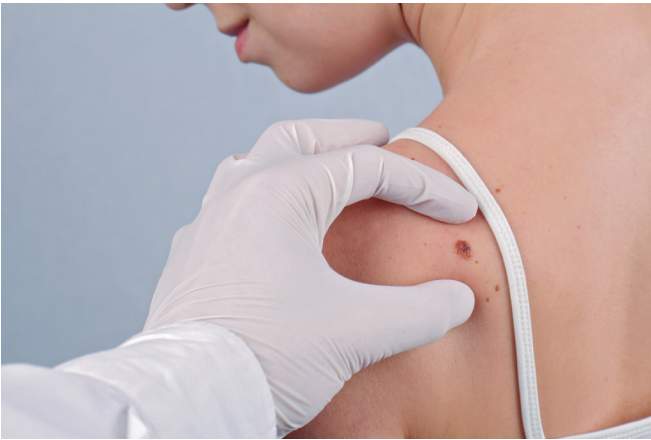

### **Seborrheic Keratosis (Wisdom Spots)**

These are the most common benign growths in older adults. They appear as one or more brown, raised warty bumps. With time the lesions can grow thicker and larger and appear to be stuck on the skin. These lesions do not have to be treated if not bothersome, however if irritated patients can have them removed. The most common way of removing is with liquid nitrogen (the cold spray).

### **Angioma**

These are overgrowths of blood vessels in the skin. There are several different types. Cherry Angiomas appear as red dots on the skin. They mainly occur on the trunk and increase in number after age 40. Spider Angiomas appear as a central red dot with surrounding smaller blood vessels (resembling a spider). These typically appear after pregnancy or when liver function is poor. Venous lakes typically

occur on the lips and usually appear blueish purple but also can appear red as well. Angiomas do not have to be removed but if the patient has problems with irritation or bleeding it can be removed easily with electrocautery or laser.

### **Dermatofibroma**

These lesions typically occur due to trauma (insect bites, folliculitis, cuts, ect. ). They typically occur as single bumps most commonly on the legs (but can occur anywhere on the body.) They typically will feel hard and will have a dimple when pinched. These lesions are usually asymptomatic but can be painful or itchy. If removal is desired because of symptoms then it can be surgically removed. Shave removal and cryotherapy can be tried but recurrence is common.

### **Sebaceous Hyperplasia**

These are common overgrowths of the sebaceous glands. These usually occur on the face but can occur on other sites. Sebaceous hyperplasia typically appear as small yellowish bumps. They can be single or multiple. These can be removed by liquid nitrogen, cautery, shave removal, or laser. These can mimic basal cell carcinomas and should always be biopsied if unsure.

### **Lentigos**

These are small pigmented flat spots on normal appearing skin. There are many different variants. Solar lentigos are the most common. These are caused by sun exposure and therefore are typically distributed in sun exposed areas. These slowly increase in number and size over time and typically appear in 30-50 year olds. Cryotherapy, bleaching cream, and laser are the most common ways to remove solar lentigos.

(cont.)

I hopes this helps in reassuring you regarding on the many benign growths. But always remember if ever in doubt- come see us! Please call to schedule an appointment and one of our providers would be happy to assist you.

*-Ashley Carriveau PA-C*

## Additional Provider

Kim Simons, PA-C will be joining Hamzavi Canton Dermatology as a provider on Mondays and Tuesdays. She is looking forward to meeting you!



**Kimberly E. Simons, M.S., P.A.-C.**, is a board-certified Physician Assistant and has been helping patients at Dermatology Specialists of Canton since 2007. Prior to becoming a Physician Assistant, Kimberly worked for six years as a Medical Assistant at Dermatology Specialists and is

very familiar with the medical, surgical and cosmetics aspects of dermatology.

Kimberly received her Bachelors degree from Central Michigan University in 2006. She completed her Master of Science degree in Physician Assistant Studies at University of Toledo in 2015.

She is a member of the American Academy of Physician Assistants and the Ohio Association of Dermatology Physician Assistants. Kimberly is excited to see you at our Canton location.

## Highly Skilled Physicians | Top Quality Care

Whatever your skin care need, call us today to set up an appointment! Same day appointments are available.

- Pediatric & Adult Dermatology
- Laser Therapy
- Photodynamic Therapy (PDT)
- Skin Cancer
- Removal of Skin Cancer, Warts and Scars
- Phototherapy
- Eczema
- Psoriasis
- Vitiligo

### Hamzavi Dermatology Fort Gratiot

2950 Keewahdin Rd. | Fort Gratiot, MI 48059  
(810) 455-1600

S. L. Husain Hamzavi, M.D.  
Fasahat Hamzavi, M.D.  
Iltefat Hamzavi, M.D.  
Meredith Price, M.D.  
Jennifer Marlin P.A.-C.  
Ashley Carriveau, M.S., P.A.-C.  
Jessica McLeod, M.S.N., FNP-BC.

### Dermatology Specialists of Shelby

50505 Schoenherr Rd., Suite 325  
Shelby Township, MI 48315 | (586) 580-1001

Ali A. Berry, M.D.  
Matteo C. LoPiccolo, M.D.  
Judy Fontana, M.D.  
Andrea Rosik, M.S., P.A.-C.

### Hamzavi Dermatology Clinton Twp.

43151 Dalcoma, Suite 1 | Clinton Township, MI 48038  
(586) 286-8720

S. L. Husain Hamzavi, M.D.  
Meredith Price, M.D.  
Jennifer Rivard, M.D.  
Jessica McLeod, M.S.N., FNP-BC.

### Dermatology Specialists of Brighton

2305 Genoa Business Park Dr., Suite 180  
Brighton, MI 48114 | (810) 355-4300

Andrea Schrieber, M.D.  
Francisca Kartono, D.O.  
Matteo C. LoPiccolo, M.D.  
Jennifer Rivard, M.D.  
Jennifer M. Reiss, M.S., P.A.-C.

### Dermatology Specialists of Canton

285 Lilley Rd. | Canton, MI 48187 | (734) 495-1506

Ali A. Berry, M.D.  
Iltefat Hamzavi, M.D.  
Andrea Schrieber, M.D.  
Francisca Kartono, D.O.  
Marsha Henderson, M.D.  
Matteo C. LoPiccolo, M.D.  
Evelyn Sommariva, M.S.P.A.-C.  
Ann Ammond LaFond, M.D.  
Kimberly Simons, M.S., P.A.-C.

### Hamzavi Canton Dermatology

8584 N Canton Center Rd. | Canton, MI 48187  
(734) 455-8180

David Blum, M.D.  
Marsha Henderson, M.D.

### Hamzavi Grosse Pointe Dermatology

18400 Mack Ave | Grosse Pointe, MI 48236  
(313) 885-1930

Nora Maya Kachaturoff, M.D.  
Meredith Price, M.D.